Dr Kwan Yeoh

www.orthosports.com.au

47-49 Burwood Road, Concord 29-31 Dora Street, Hurstville 119-121 Lethbridge Street, Penrith 20 Lexington Drive, Bella Vista



Dr Kwan Yeoh

www.orthosports.com.au

Ulnar-sided wrist pain



Difficult diagnosis

Difficult treatment plan

So... simple flowchart...



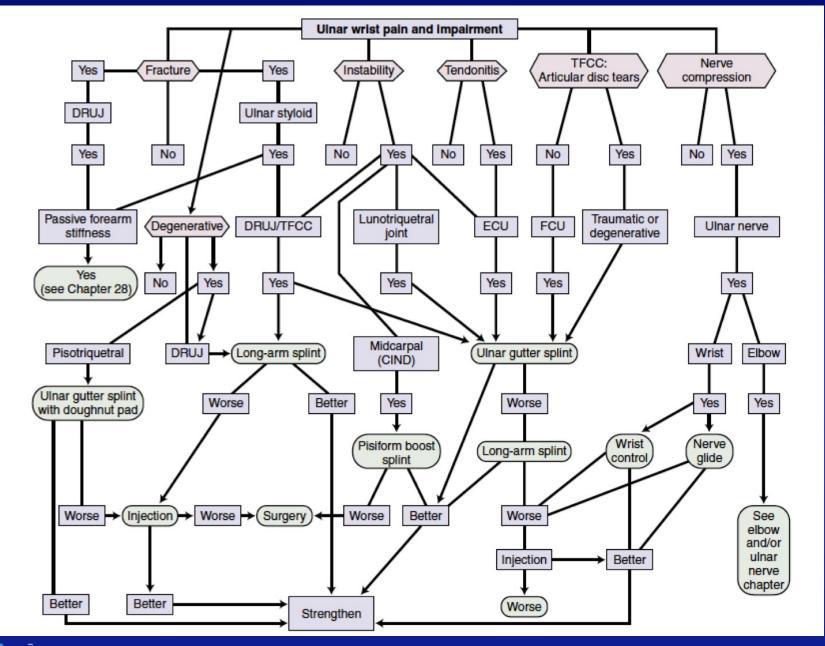



History



Examination



Dr Kwan Yeoh Hand, Wrist & Upper Limb Surgeon

Investigations

- Confirm a diagnosis
- Pick the right imaging modality
- X-ray almost always
- Ultrasound rarely
- CT vs MRI

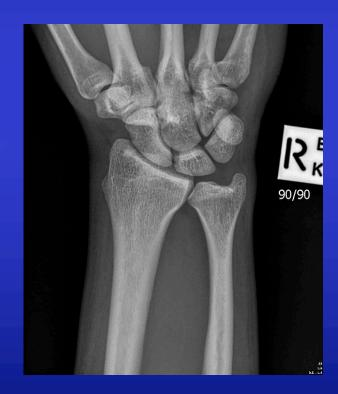



Dr Kwan Yeoh Hand, Wrist & Upper Limb Surgeon

The role of injections?

Set expectations

Diagnostic

• Therapeutic – sort of...

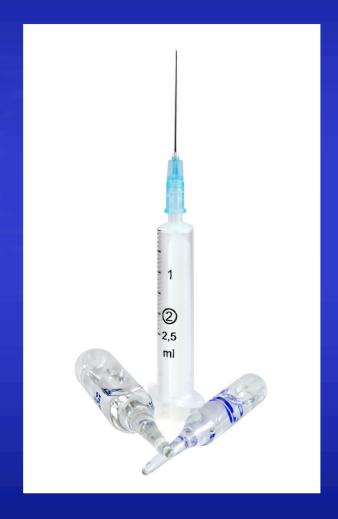



Is this like back pain?

- Treatment not straightforward
- Duration to improve
- May never be normal





Acute injuries

- Fractures:
 - Carpal bones CT scan?

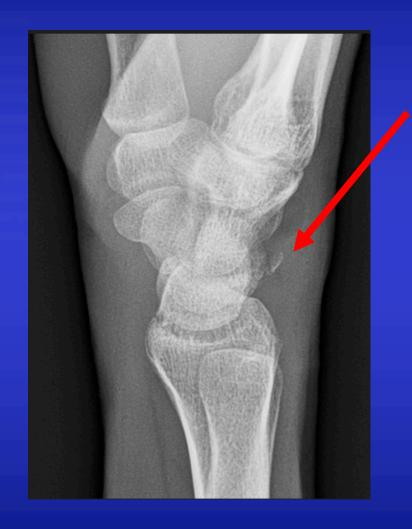



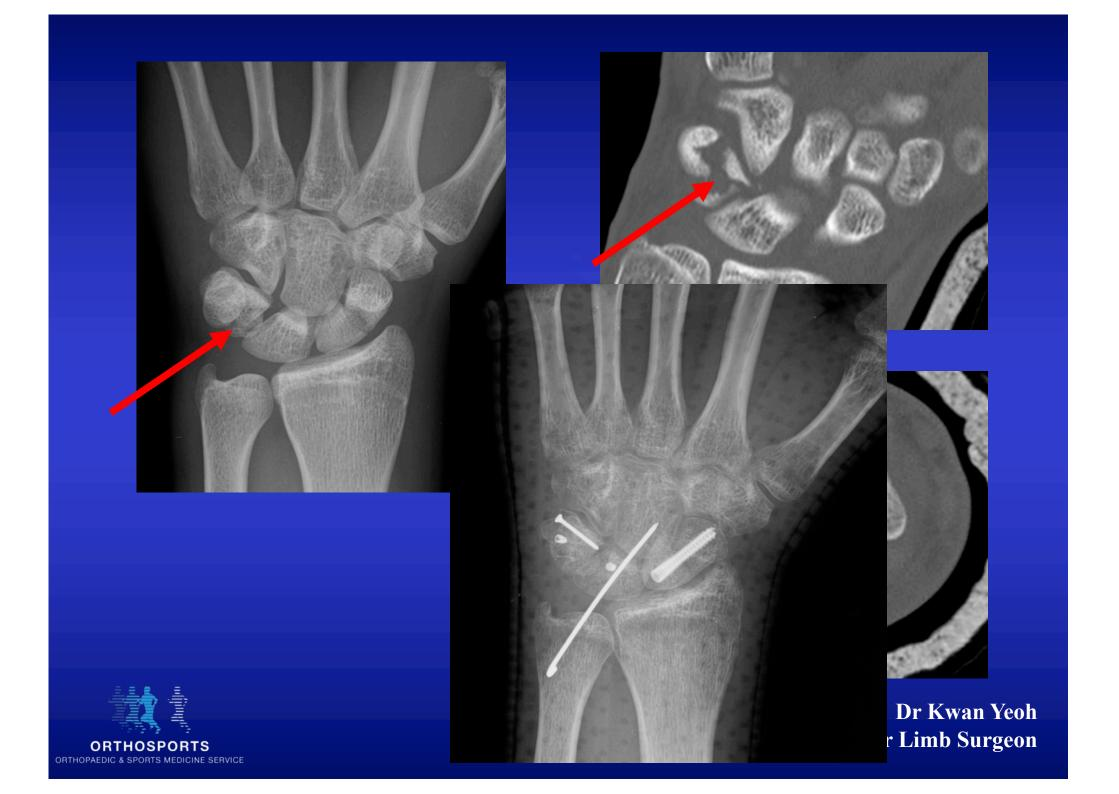

Acute injuries

- Fractures:
 - Carpal bones CT scan?
 - Base 4th/5th metacarpals 0

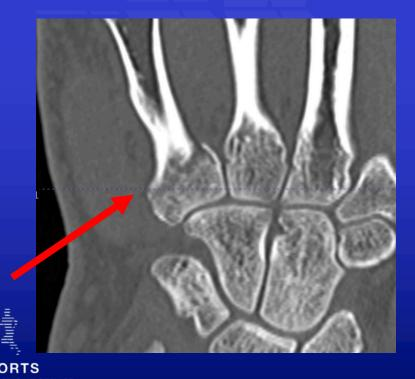

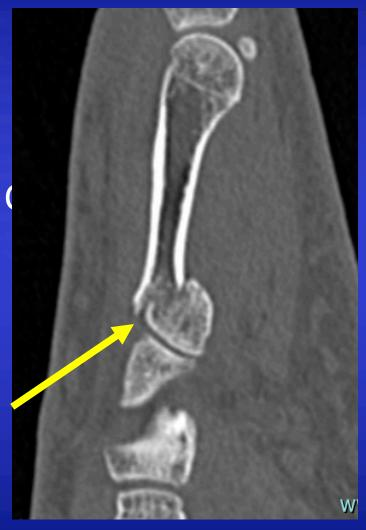

Dr Kwan Yeoh Hand, Wrist & Upper Limb Surgeon

Acute injuries

- Fractures:
 - Carpal bones CT scan?
 - Base 4th/5th metacarpals CT scan?
 - Distal ulna
 - Distal radius
- Surgery for carpal fractures?
 - Associated with instability
 - Structural

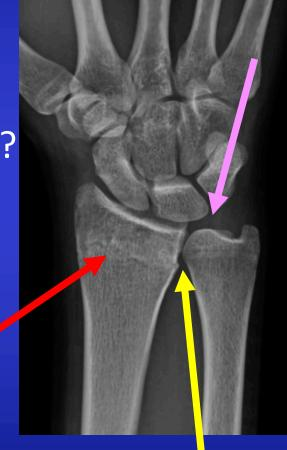



Chronic injuries



TFCC

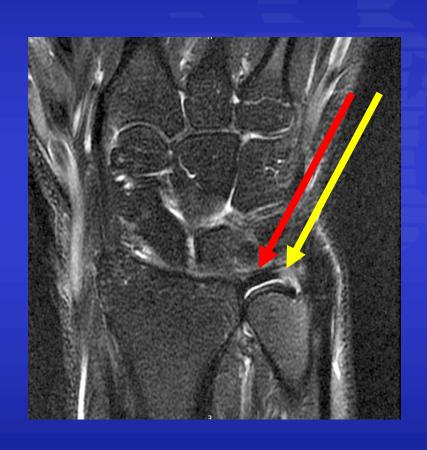

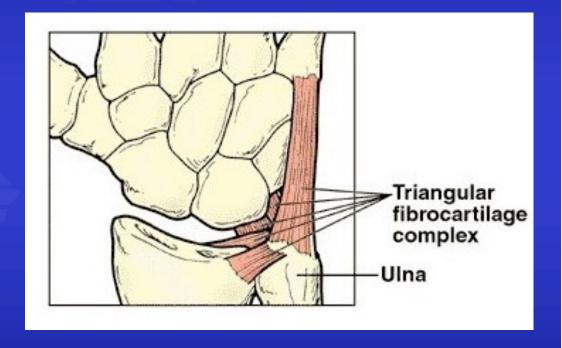



TFCC

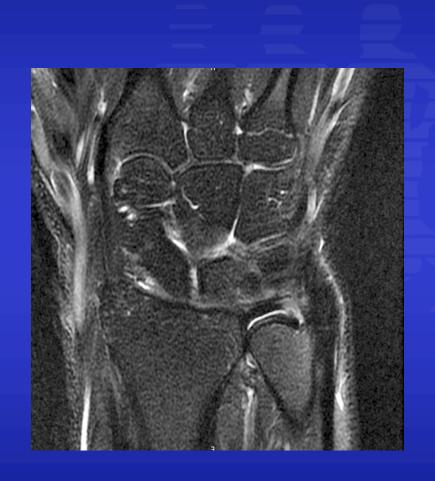

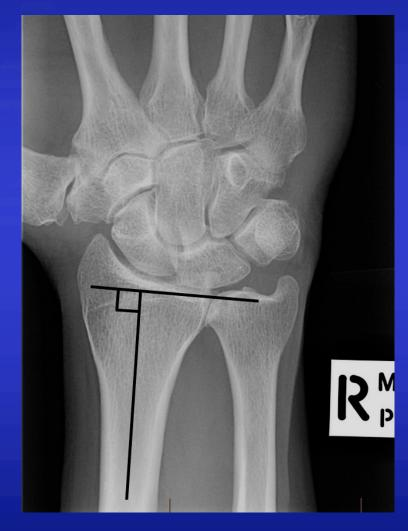



Dr Kwan Yeoh Hand, Wrist & Upper Limb Surgeon

Ulnocarpal abutment syndrome

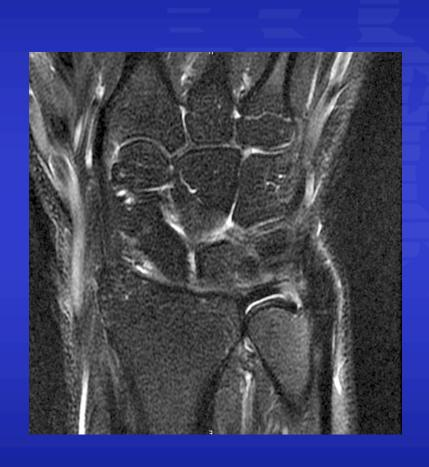

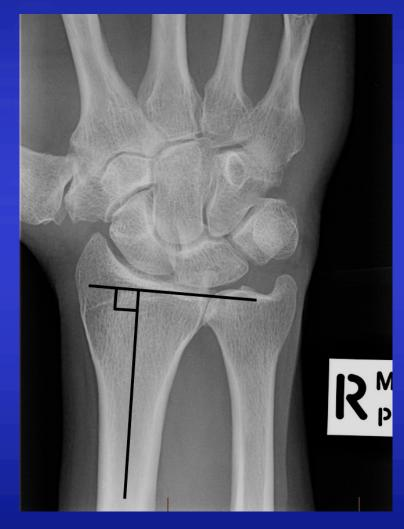



Dr Kwan Yeoh Hand, Wrist & Upper Limb Surgeon

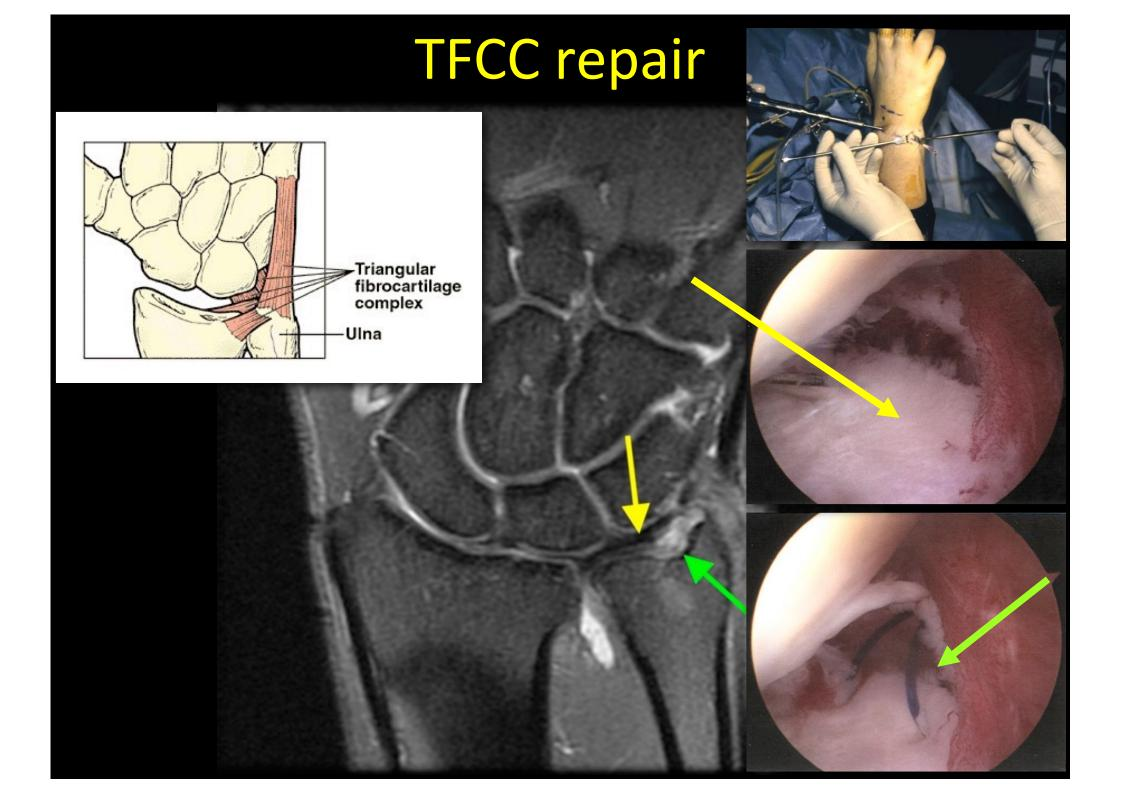

Ulnar shortening osteotomy

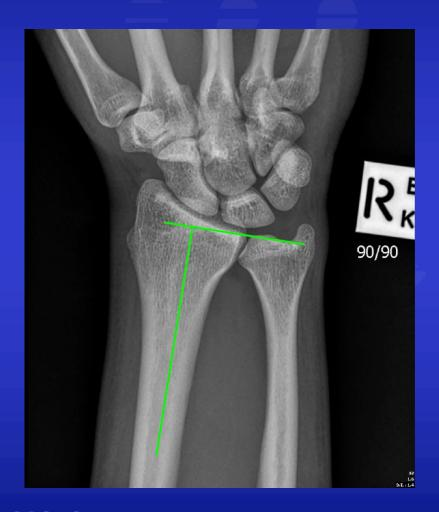

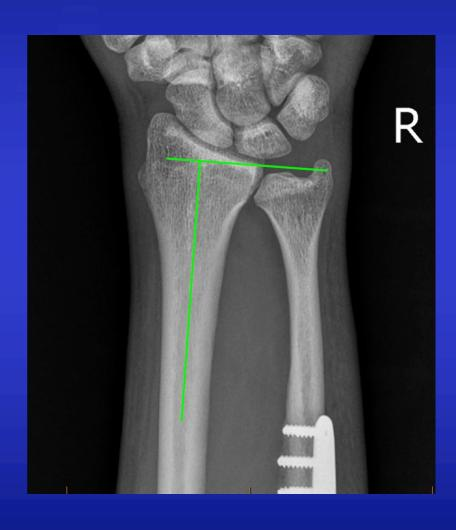



Ulnar shortening osteotomy

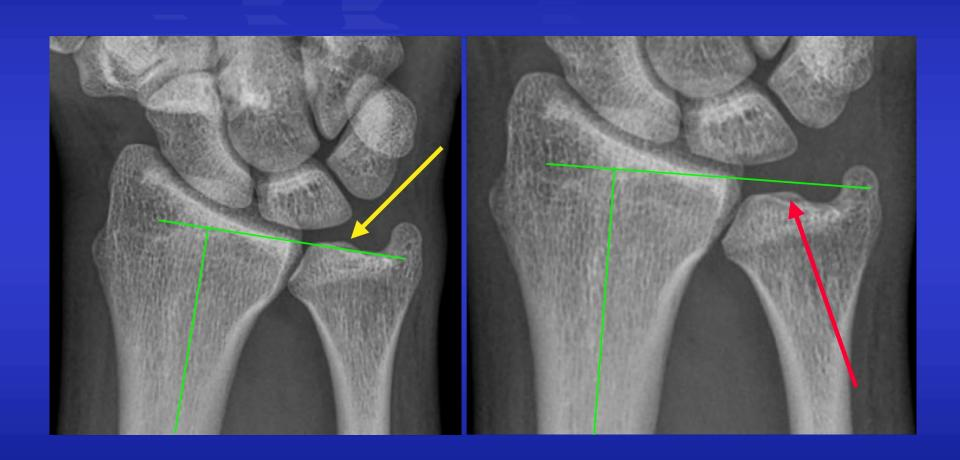



Arthritis

"There's nothing you can do about it"

- DRUJ
- Pisotriquetral joint

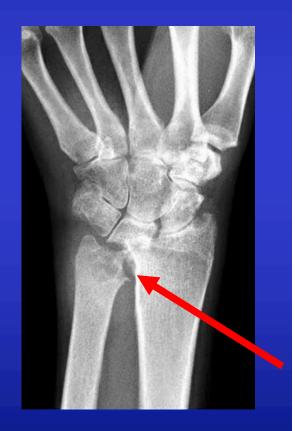



- Avoid surgery as long as possible
 - Analgesic medications
 - Activity modification
 - Splint
 - Physiotherapy
 - Injection

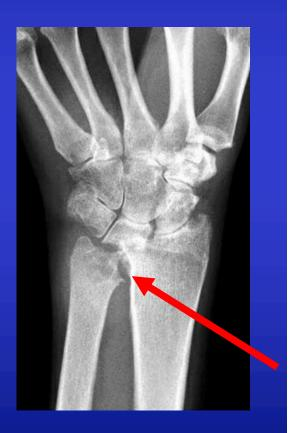



- Hemiresection of ulnar head (Bower)
- Sauve-Kapandji procedure
- Resection of ulnar head (Darrach)
- Ulnar head replacement
- DRUJ replacement

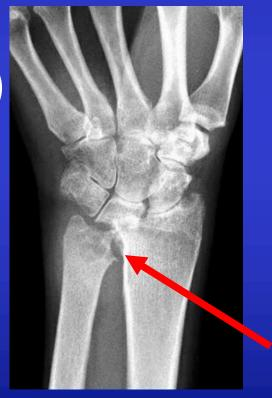



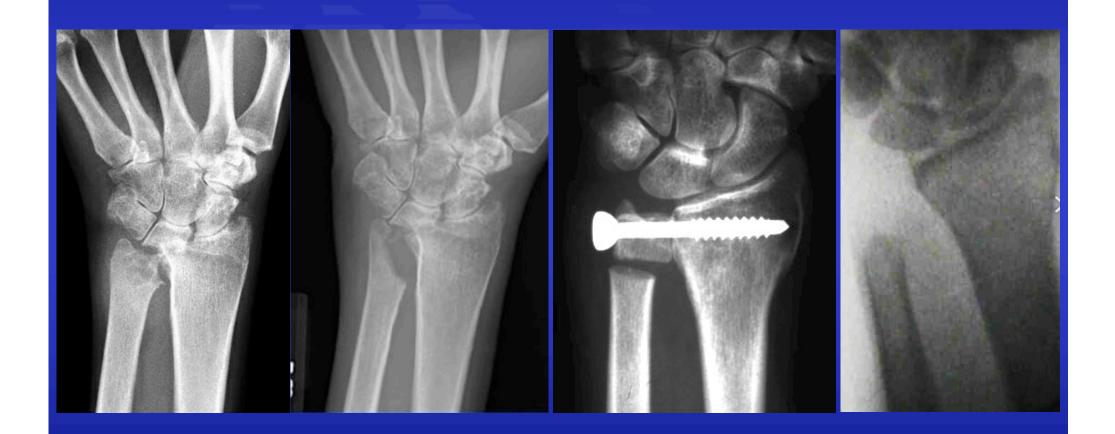



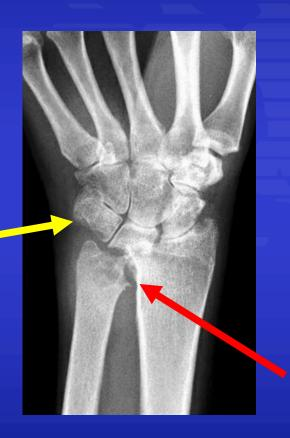

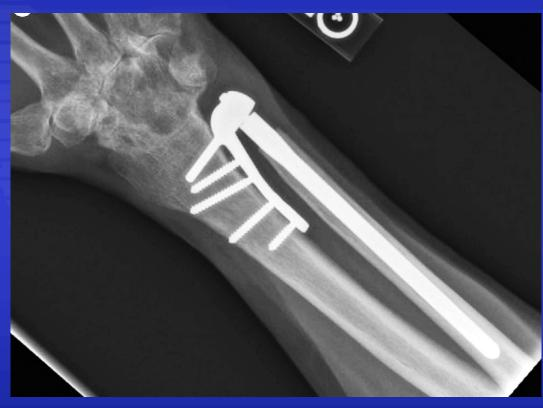



Dr Kwan Yeoh Hand, Wrist & Upper Limb Surgeon

Pisotriquetral joint arthritis

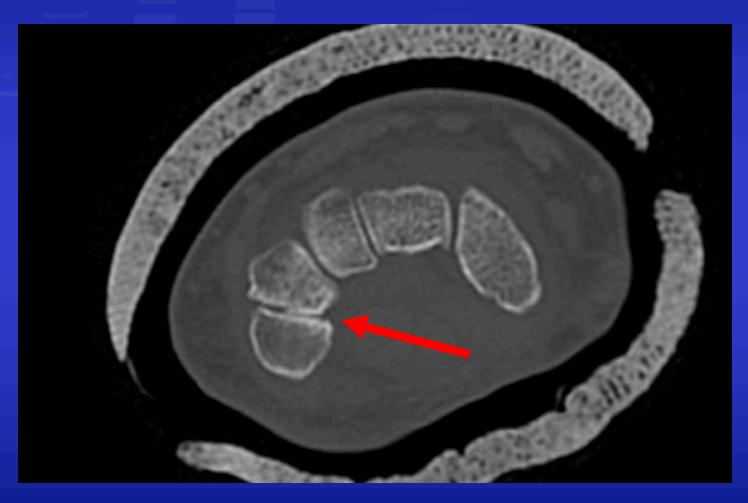



ECU Tendon

- Tendinopathy
- Instability
- Tear

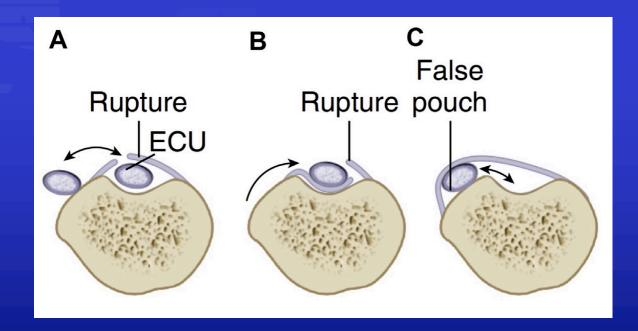



Other

- Vascular:
 - Ulnar artery thrombus
 - Central to peripheral embolus
- Neuroma
- Ulnar nerve compression (Guyon canal)



Ulnar-sided wrist pain

Take-home essential

Precise history & examination are key to diagnosis & treatment



